

# **ORIGINAL ARTICLE**

# Evaluation of Clinical and Histopathological Diagnosis of Kaposi's Sarcoma at Muhimbili National Hospital, Dar es Salaam, Tanzania

# Edrick M Eliasa\* and Amos Rodger Mwakigonjab

<sup>o</sup>Department of Pathology, Catholic University of Health and Allied Sciences, Mwanza, Tanzania; <sup>b</sup>Department of Anatomical Pathology, Muhimbili University of Health and Allied Sciences, Dar es Salaam, Tanzania.

Correspondence to Edrick M Elias (<u>mtalemwae@gmail.com</u>)

### **ABSTRACT**

**Background:** Treatment and outcome of Kaposi's sarcoma (KS) depend on a correct histopathological diagnosis, however, most KS cases in developing countries are diagnosed clinically without histopathological confirmation, which results in either over or under-diagnosis. Also, due to the number of histopathological mimickers in different stages of KS which include benign to fatal conditions, the histopathological diagnosis of KS is not always correct. However, the HHV-8-LANA-1 Immunohistochemical (IHC) stain is positive in nearly all KS lesions and is considered to be an important diagnostic tool to differentiate KS from its histological mimickers. This study aimed to determine the quality of Kaposi's sarcoma diagnosis at MNH and whether it can be improved by the routine of HHV-8-LANA-1 immunohistochemical stain.

**Methodology:** This was a retrospective cross-sectional hospital-based study of all KS cases diagnosed either by clinical, histopathological, or both in 2018. KS was diagnosed based on H&E morphology and confirmed by HHV-8-LANA-1 immunohistochemistry. The diagnosis utility of clinical and histopathology was compared with HHV-8-LANA-1

immunohistochemistry.

**Results:** There was almost perfect agreement between initial and reviewed histopathology for KS diagnosis (Kappa value= 0.892, *p-value=0.00*). The clinical diagnosis concordance rate was 61% with no agreement (Kappa value -0.123, *p-value=0.102*). Clinical differential diagnosis included a wide range of pathological conditions ranging from less severe inflammatory to fatal malignant conditions. There was a substantial agreement between initial histopathology and HHV-8-LANA-1 IHC for KS diagnosis (Kappa=0.70, *p-value.000*) with a histopathology concordance rate of 88%. **Conclusion:** Histopathological examination of all clinical KS suspicions and HHV-8-LANA-1 immunohistochemistry confirmation is required since the study showed that the histopathology misdiagnosis of KS at MNH was unlikely to be the result of human error. We recommend that in every clinically suspected KS case, an adequate tissue biopsy should be taken for histopathology analysis and HHV8-LANA-1 immunostaining to avoid inappropriate treatment.

#### **BACKGROUND**

Raposi's sarcoma (KS) is a systemic multifocal angiomatous tumor that expresses both vascular and lymphatic endothelial markers by Immunohistochemistry (IHC). Clinically, it is characterized by multiple red to purple macular to papular, slowly growing lesions. The tumor is associated with infection by KS-associated herpes virus (KSHV). Epidemiologically, it is classified as Classical KS, Endemic African KS, and Iatrogenic KS secondary to immunosuppression in organ transplant patients and acquired immunodeficiency syndrome (AIDS) related KS. Nevertheless, the increased incidence of human immunodeficiency virus (HIV) in Africa makes it both clinically and histologically difficult to distinguish Endemic African KS and AIDS-related KS in people living with HIV. Despite the global decrease in KS incidence, AIDS-related KS is

still prevalent in several Southern and Eastern African countries and is estimated to be the leading cause of all cancer mortality in 2018.<sup>4</sup> Despite the significant decline in HIV incidence in Tanzania (estimated to be 4.6% overall, in urban setting the incidence is still high which is 7.5%.<sup>5</sup> This situation contributes to persistence of AIDS-related KS. Tanzania is a sub-Saharan Africa country in the KS belt, presumed to have a high incidence of KS, but due to the absence of a population-based cancer registry, reliable data on KS incidence is lacking. KS in Tanzania is estimated to rank among the top four cancers.<sup>4</sup> Hospital-based studies in Tanzania have shown incidence between 2.4% to 12%.<sup>6-9</sup> Diagnosis of KS is not straightforward both clinically and histologically due to other lesions that mimic KS ranging from benign to life-threatening aggressive conditions.<sup>10-12</sup>

The clinical differential diagnosis for KS depending on

the stage, includes warts and dermatofibroma, acute or life-threatening conditions such as bacillary angiomatosis, lymphoma, squamous cell carcinoma and other nonneoplastic conditions such as psoriasis, sarcoidosis and tuberculosis. 10-14 The histopathological diagnostic challenges and KS mimickers also depend on pathological stages. The patch stage represents early lesion in KS development, and this is the most challenging stage in histological diagnosis. Early histologic changes which include mild inflammatory infiltrates, newly formed slitlike or jagged vascular spaces, and promontory sign may be inconspicuous and for that reason, it can be missed on biopsy. 15,16

The histopathology differential diagnosis patch and plagues KS stages include chronic inflammation, granulation tissue, vascular anomalies, tufted angioma, targetoid hemosiderotic hemangioma, cavernous hemangioma, and acroangiodermatitis. 15,17,18

In the nodular stage, histopathology diagnostic features are well established and thus pose fewer diagnostic challenges, but sometimes the differential diagnoses in this stage include; angiosarcoma, spindle cell hemangioma, dermatofibroma, dermatofibrosarcoma protuberans, and pyogenic granuloma.<sup>15</sup> In a study done in South Africa, when clinical suspicion of KS was evaluated against histopathology and Human herpes virus 8 latent nuclear antigen 1 (HHV8-LANA-1) immunohistochemical stain clinical discordant rate was 30.2%, and in the same study, histology when compared with HHV8-LANA-1 immunohistochemical staining the histology discordant rate was 9.2%.12 Also, in a study by Erin Amerson et al, in Kenya and Uganda among people living with HIV, the clinical positive predicted value was 77% and the discordant rate between East African Pathologists and United States of America-based Dermatopathologists was 31%, sensitivity and specificity of 68% and 89%, respectively.<sup>10</sup> HHV-8-LANA-1 is expressed up to 100% in KS lesion biopsies and detection of HHV8 on tissue is diagnostic for Kaposi's sarcoma, 11,19-23 which is a readily available and cost-effective method to confirm KS diagnosis. No difference in the detection of KSassociated virus on tissue between HHV-8-LANA-1 immunohistochemistry and the molecular techniques.<sup>24,25</sup>

The HHV-8-LANA-1 immunohistochemical confirmation of KS was not routine at Muhimbili National Hospital (MNH). To the best of our knowledge, there is no published information regarding the clinical and histological diagnostic accuracy of KS at MNH. This study was helpful in determining whether routine KS diagnosis would be improved by the use of HHV-8-LANA-1 immunohistochemical stain.

# MATERIALS AND METHODS

**Study Setting** 

This study was conducted at MNH, Central Pathology Laboratory (MNH CPL). MNH is a National Referral Hospital, Research Center, and MUHAS teaching hospital located in Dar es Salaam, Tanzania. There are Dermatologists in the department of internal medicine at MNH.

The CPL receives biopsies from different health facilities in Tanzania. KS is diagnosed at MNH mainly through H&E- stained histomorphology evaluation. HHV-8 LANA-1 immunostaining is not routinely done. Most Pathologists at MNH are general Pathologists, except one who is a Dermatopathologist.

#### Study Design and Duration

This was a one-year retrospective cross-sectional hospitalbased study.

**Study population**All KS cases were diagnosed either by clinical, histopathological, or both from 1st January to 31st December 2018.

#### **Inclusion and Non-Inclusion**

The study included all KS cases with clinical and/or histopathology diagnosis of KS and it excluded cases whose tissue blocks could not be retrieved for subsequent HHV-8-LANA-1 immunohistochemical stains and those whose tissue quality was poor for histomorphology and immunohistochemical evaluation.

#### Sampling and Sampling

All 130 KS cases diagnosed in the year 2018 were included in the study.

# **Data collection**

Clinical parameters were retrieved from histopathology request forms; histopathology diagnosis was also confirmed in the hospital laboratory system. Hematoxylin and eosin (H&E) stained slides and tissue blocks were retrieved from the archive and missing slides were restained.

#### Hematoxylin and Eosin Staining

The formalin fixed paraffin embedded tissue blocks were sectioned by using a manual microtomy set at four micrometers, the tissue ribbons were placed in a warm water bath at 50°C and then placed in a glass slide to make a tissue section. The tissue sections were drained and placed in a hot plate at 60°C for 30 minutes for dewaxing. The tissue sections were then placed in two changes of xylene each for 10 minutes to remove paraffin wax. The tissue sections were rehydrated in descending concentrations of ethyl alcohol, from absolute alcohol to tap water. The tissue sections were stained in Harris hematoxylin for 10 minutes. The stained tissue sections were rinsed in tap water and then differentiated by using 1% acid alcohol for 10 seconds. The tissue section was rinsed in tap water and then bluing was done using running tap water for 10 minutes. The tissue sections were then counterstained in 1% aqueous eosin for 3 minutes and then rinsed in tap water, followed by dehydration through ascending concentrations of ethyl alcohol from 95% to absolute alcohol. Tissue clearing was done through two changes of xylene for 5 minutes each and then mounted with a semi-automated coverslipping machine.

# Immunohistochemistry (IHC) Staining and Evaluation

Four-micrometer tissue sections from formalin-fixed paraffin-embedded (FFPE placed on positively charged glass slides were examined immunohistochemically using mouse ant-HHV-8-LANA-1 monoclonal antibody (clone

13B10) batch number 05269229001 ready to use.

sections were stained with immunostainer (Ventana GX) using heat-induced epitope retrieval by Tris buffer, PH 7.6 for 32 minutes, and OptiView peroxidase inhibitor was applied for 4 minutes to block endogenous peroxidase activity. The primary antibody was incubated for 32 minutes. Detection was by Ventana OptiView DAB detection kit which was composed of HQ universal linker incubated for 8 minutes, OptiView HRP Multimer incubated for 8 minutes, OptiView H2O2 and DAB incubated for 8 minutes followed by OptiView copper incubated for 4 minutes. Hematoxylin II was incubated for 12 minutes for counterstaining followed by a bluing agent and coverslipping. A piece of the known case of KS was mounted on every test slide as a positive control and an internal negative control was used.

Strong, diffuse, nuclear staining in >10% of tumor cells was considered HHV-8-LANA-1 positive results. In all cases, positive control stained positive. The interpretation was done by two independent pathologists.

#### **Data Analysis**

Data were recorded and analyzed in SPSS version 20. Age and duration of symptoms were summarized in range and median. Kappa was used to measure interrater reliability between two variables and a value above 0.00 was considered as an agreement. Concordance rate, positive predictive value, and sensitivity were calculated between clinical KS diagnosis against HHV-8-LANA-1 IHC, and initial histopathology diagnosis against HHV-8-LANA-1 IHC. Discordances were further classified as a false positive or false negative and categorized as inflammatory, benign, and malignant. The results were compared with the findings from the literature; reasons for differences or similarities were discussed. Also, recommendations on useful good practices were proposed.

#### **Ethical Review and Approval**

Ethical clearance to conduct this study was obtained from the Muhimbili University of Health and Allied Sciences (MUHAS) Institutional Review Board IRB) (Ref no: DA287/298/01A) and permission to conduct the

study was obtained from the Executive Director of MNH through the Head of the Histopathology unit.

Patients' information was strictly kept confidential; no patient names or other clinical information were revealed to any person not involved in this research. This study did not have any adverse effects on the subject's health. Research identity code numbers were used instead of the names of patients.

# **RESULTS**

One hundred thirty (130) patients were recruited; 5 cases were excluded because tissue blocks could not be traced in 3 cases and 2 cases were inadequate tissue biopsy for interpretation. The majority were male 71(56.8%), age range of 9-86 years with a median age of 41±15.5; HIV status was not reported in 47(37.6%), and HIV positive 62(49.6%), on ART 46(74.2%). Lesions were mainly cutaneous 74(75.2%) with a median symptom duration of 6 months, and lower limbs were the most biopsied site 67(53.6%). Among 125 cases, 88(70%) were HHV-8-LANA-1 IHC confirmed KS, and 9 (10.2%) among confirmed KS cases were HIV negative and classified as Endemic African KS. There was almost perfect agreement between initial and reviewed histopathology for KS diagnosis (Kappa value= 0.892, p-value= 0.000) (Table 1). There was no agreement between clinical and HHV-8-LANA-1 IHC for KS diagnosis (kappa -0.123, p-value=0.102) with a clinical diagnosis concordance rate of 61% and a positive predictive value of 67.5% (Table 1).

Clinically KS was wrongly diagnosed in 35 cases, and it was missed 15 cases which include a wide range of pathological conditions ranging from less severe inflammatory to fatal malignant conditions (Table 2). Also, there was a substantial agreement between initial histopathology and HHV-8-LANA-1 IHC for KS diagnosis (Kappa=0.70, *p-value 0.000*) with a histopathology concordance rate of 88% and a positive predictive value of 88.4% (Table 1). Pyogenic granuloma was the most common differential diagnosis difficult to differentiate from KS (Table 3). This study also demonstrated a rare case of nasopharyngeal KS (Figure 1) and gastric KS (Figure 2).

TABLE 1: Summary of Agreement between Initial and Reviewed Histopathology, Concordance Rate between Clinical and HHV-8-LANA-1 Immunohistochemistry (IHC), and Concordance Rate between Initial Histopathology and HHV-8-LANA-1 IHC for KS Diagnosis

Analysis	Kappa value	P-Value	Concordance rate (%)	<b>PPV</b> (%)
Initial against reviewed histopathology diagnosis	0.892	0.000	-	-
Clinical diagnosis against HHV-8-LANA-1 IHC	-0.123	0.102	61	67.5
Initial histopathology diagnosis against HHV-8-LANA-1 IHC	0.70	0.00	88	88.4

False positive		False-negative	(N=48)
Malignant	Cutaneous T cell lymphoma (1) Burkitt's Lymphoma (1) Large B cell lymphoma (1) DFSP (2) Epithelioid sarcoma (1) Leiomyosarcoma (1) Malignant hemangioendothelioma Mucoepidermoid carcinoma	Lymphoma (1) Recurrent sarcoma (2) Rhabdomyosarcoma (2) Leiomyosarcoma (1) Nasopharyngeal carcinoma (1) Squamous cell carcinoma (1)	2 3 3 3 2 2 1
Benign	Granuloma pygenicum (5) Benign fibrous histiocytoma (1) Giant cell tumor Hemangioma Neurofibroma Pseudo epitheliomatous hyperplasia Lentigo	Hemangioma (2) Lipoma (1)	7 2 1 2 2 1 1
Inflammatory	Eosinophilic pustular folliculitis (1) Histoplasmosis (1) Maduro mycosis Granulation tissue (3) Panniculitis (1) Stasis dermatitis Tuberculosis Verrucous vulgaris Vasculitis	Lymphogranuloma inguinale (1) Tuberculous adenitis (1)	2 2 1 4 2 2 1 1 2

	False positive	False-negative	(N=15)
Malignant	Leiomyosarcoma Dermatofibrosarcoma protuberans		
Benign	Granuloma pyogenicum (3) Benign fibrous histiocytoma Hemangioma	Granuloma pyogenicum (1)	4 1 2
Inflammatory	Vasculitis (1) Stasis dermatitis (2) Panniculitis (1)	Chronic inflammation-NOS (1) Granulation tissue (1)	2 3 1

FIGURE 1: Concordant Pair of Histopathology and Positive HHV-8-LANA-1 IHC in a Rare Case of Nasopharyngeal Kaposi's Sarcoma

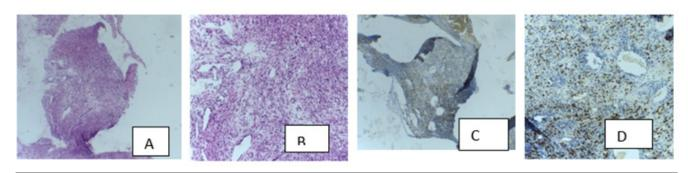

(A) H&E at 40x, (B) H&E at 100x, (C) Positive HHV-8-LANA-1 IHC at 40x and (D) Positive HHV-8-LANA-1 IHC at 100x.

FIGURE 2: Concordant Pair between Histopathology and Positive HHV-8-LANA-1 IHC in Case of Gastric Kaposi's Sarcoma in a Case of Gastric Kaposi's Sarcoma

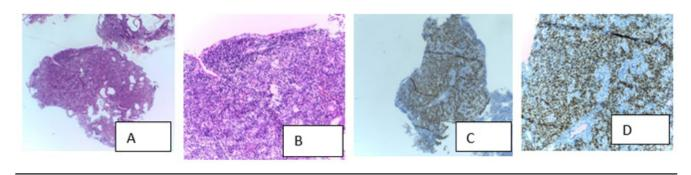

(A) H&E at 40x, (B) H&E at 100x, (C) Positive HHV-8-LANA-1 IHC at 40x and (D) Positive HHV-8-LANA-1 IHC at 100x

FIGURE 3: Discordant Pair of Leiomyosarcoma Cases which was Diagnosed as Kaposi's Sarcoma by Histopathology before HHV-8-LANA-1 IHC

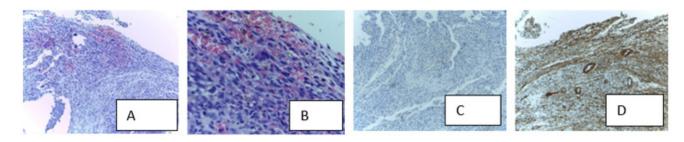

(A) H&E at 100x, (B) H&E at 400x, (C) Negative HHV-8-LANA IHC at 100x and (D) Smooth muscle actin IHC at 100x

FIGURE 4: Early Kaposi's Sarcoma with Inconspicuous Histopathological Features which was Diagnosed as Chronic Inflammation NOS before HHV-8-LANA-1 IHC.

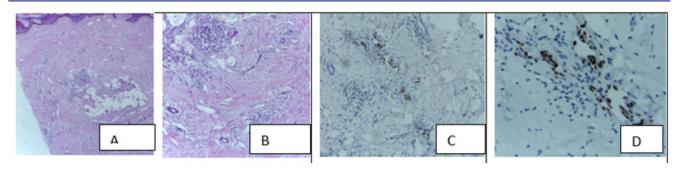

(A) H&E at 100x, (B) H&E at 400x, (C) Negative HHV-8-LANA IHC at 100x and (D) Smooth muscle actin IHC at 100x

#### **DISCUSSION**

Among all confirmed KS, HIV negative was 10.2% thus classified as Endemic African Endemic KS, which was higher than reported by Amos R Mwakigonja et al MNH in 20079 but slightly lower than that reported by Wamburu et al at Kilimanjaro Christian Medical Center (KCMC).<sup>3</sup> This difference could be due to improvement in current HIV/AIDS transmission prevention programs. Nevertheless, due to the high incidence of HIV in Africa, it poses a challenge for both clinical and histopathological to distinguish Endemic African KS and AIDS-related KS in the people living with HIV (PLWH).3 The clinical and demographic characteristics of KS are variable.26 There was a wide age range from children to elderly, which implies that KS can occur at any age. The median age was similar to reported in a local study at ORCI,<sup>27</sup> and the median duration of symptoms was 6 months which was similar to Kamyab et al and Chalya et al studies.<sup>7,28</sup>

Complete and accurate clinical history including HIV status is important for histopathological diagnosis of KS. In our study significant number of patients' HIV status was not reported and even among people living with HIV (PLWH), a similar high rate of under-reporting of HIV status was showed by Louis-Jacque van Bogaert in South Africa, was comparably higher than our findings. This study also has demonstrated one case of nasopharyngeal KS, which is extremely rare. HIV spatient was 32 years old female, HIV seroconverted, on ART with nasopharynx mass extending to the nasal cavity.

Despite the clinical relevance of KS in Tanzania, little is known about the precision of its clinical suspicion. Our current study showed no agreement between clinical and HHV-8-LANA-1 IHC for KS diagnosis with a relatively low concordance rate and positive predictive rate, which were lower than reported in South Africa, 12 and in studies done in Kenya and Uganda. 10 This dissimilarity may be due to difference in a number of experienced clinicians in different countries. In terms of good clinical practice, this suggests that reliance on visual impressions alone needs to be stopped. When KS was not a correct clinical diagnosis, differential diagnoses ranged from self-limiting

inflammatory conditions to fatal malignant conditions with different management and required appropriate distinction.

Currently, in Tanzania there is good progress in the availability of histopathology services, however, in most of the anatomical pathology departments, KS diagnosis is done by routine H&E histopathology alone. Almost perfect agreement between initial and reviewed H&E histopathological diagnosis of KS indicates that misdiagnosis is unlikely to be due to human error. To the best of our knowledge, this is the first study done in Tanzania to assess the correctness of the histopathology diagnosis of KS. Also, our current study showed substantial agreement between initial histopathology and HHV-8-LANA-1 IHC with a high concordance rate and positive predicted value. This agreement was higher compared to the study done in Uganda and Kenya, 10 but this was slightly lower than a study done in South Africa, 12 the differences could be due to different level of histopathology subspecialties among countries.

The diagnostic difficulty was common in differentiating granuloma pyogenicum from KS by histomorphology. This diagnostic challenge was also reported in other studies. 10-12,22 One case with histomorphology features of KS was a leiomyosarcoma as it was negative for HHV-8-LANA-1 IHC but positive to smooth muscle actin IHC, this implicates consideration of non-vascular soft tissue lesions as KS histopathological differential diagnosis (Figure 3). Furthermore, three cases with histomorphology features of chronic inflammation NOS (Figure 4), granulation tissue, and panniculitis, respectively were positive for HHV-8-LANA-1 IHC. This demonstrates that histopathological features of KS may be missed in the early stage, and these are cases that may require routine HHV-8-LANA-1 IHC stain as pointed out by Radu et al and Grayson W.15,16

#### **Study limitations**

Being a retrospective study relevant clinical information was missing in a significant number of cases which might have affected the association between clinical features and KS and other information such as CD4+ counts could not be assessed.

# **CONCLUSION AND RECOMMENDATIONS**

Histopathological examination of all clinical KS suspicions and HHV-8-LANA-1 immunohistochemistry confirmation are required since the study showed that the histopathology misdiagnosis of KS at MNH was unlikely to be the result of human error.

We recommend that in every clinically suspected KS case, an adequate tissue biopsy should be taken for histopathology analysis and HHV8-LANA-1 immunostaining to avoid giving inappropriate treatment.

## **REFERENCES**

- 1. Pyakurel P, Pak F, Mwakigonja AR, Kaaya E, Heiden T, Biberfeld P. Lymphatic and vascular origin of Kaposi's sarcoma spindle cells during tumor development. Int J Cancer. 2006;119(6):1262-1267. doi:10.1002/ijc.21969
- Wen KW, Damania B. Kaposi sarcoma-associated herpesvirus (KSHV): Molecular biology and oncogenesis. Cancer Lett. 2010;289(2):140-150. doi:10.1016/j. canlet.2009.07.004
- 3. Wamburu G, Masenga E, Moshi E, Schmid-Grendelmeier P, Kempf W, Orfanos C. HIV associated and non HIV associated types of Kaposi's sarcoma in an African population in Tanzania. Status of immune suppression and HHV-8 seroprevalence. Eur J Dermatology. 2006;16(6):677-682. doi:10.1684/EJD.2006.0015
- 4. Bray F, Ferlay J, Soerjomataram I, Siegel RL, Torre LA, Jemal A. Global cancer statistics 2018: GLOBOCAN estimates of incidence and mortality worldwide for 36 cancers in 185 countries. CA Cancer J Clin. 2018;68(6):394-424. doi:10.3322/caac.21492
- Global AIDS Monitoring. Progress reports submitted by countries - United Republic of Tanzania. Ctry Prog Rep. Published online 2020:5-48. https://www. unaids.org/en/dataanalysis/knowyourresponse/ countryprogressreports/2020countries
- 6. Koski L, Ngoma T, Mwaiselage J, Le L, Soliman AS. Changes in the pattern of Kaposi's sarcoma at Ocean Road Cancer Institute in Tanzania (2006–2011). Int J STD AIDS. 2015;26(7):470-478. doi:10.1177/0956462414544724
- 7. Chalya PL, Mbunda F, Rambau PF, et al. Kaposi's sarcoma: A 10-year experience with 248 patients at a single tertiary care hospital in Tanzania Cancer. BMC Res Notes. 2015;8(1):1-10. doi:10.1186/s13104-015-1348-9
- 8. Semango GP, Charles RM, Swai CI, et al. Prevalence and associated risk factors for Kaposi 's sarcoma among HIV-positive patients in a referral hospital in Northern Tanzania: a retrospective hospital-based study. BMC Cancer. 2018;18(1258):1-8.
- 9. Kaaya E, Pak F, Pyakurel P, et al. Oral Kaposi's sarcoma in Tanzania: Presentation, immunopathology and human herpesvirus-8 association. Oncol Rep. 2007;17:1291-1299. doi:10.3892/or.17.6.1291
- 10. Amerson E, Woodruff CM, Forrestel A, et al. Accuracy

- of Clinical Suspicion and Pathologic Diagnosis of Kaposi Sarcoma in East Africa. J Acquir Immune Defic Syndr. 2016;71(3):295-301.
- 11. Speicher DJ, Wanzala P, Lima MD, et al. Diagnostic challenges of oral and cutaneous Kaposi 's sarcoma in resource-constrained settings. J Oral Pathol &medicine. 2015;44:842-849. doi:10.1111/jop.12315
- 12. van Bogaert LJ. Clinicopathological Proficiency in the Diagnosis of Kaposi's Sarcoma. Isrn Aids. 2012;2012:1-7. doi:10.5402/2012/565463
- 13. Naidoo N, Ramdial P, Kuppusamy JB, Naidoo T, Pillay B.Kaposi Sarcoma with Abscessing Clinicopathologic Morphology. J AIDS Clin Res. 2017;08(09). doi:10.4172/2155-6113.1000726
- 14. Pileri A, Orioni G, Zengarini C, Grandi V, Piraccini BM, Gaspari V. Violaceous Lesions on the Leg: What Else Apart from Kaposi Sarcoma? Differential Diagnosis with a Narrative Review of the Literature. Dermato. 2023;3(1):56-68. doi:10.3390/dermato3010005.
- 15. Grayson W, Pantanowitz L. Histological variants of cutaneous Kaposi sarcoma. Diagn Pathol. 2008;3(1):1-11. doi:10.1186/1746-1596-3-31.
- 16. Radu O, Pantanowitz L. Kaposi Sarcoma. Arch Pathol Lab Med. 2013;137(2):289-294. doi:10.5858/arpa.2012-0101-RS.
- 17. Kandemir NO, Barut F, Do B, et al. Case Report Cavernous Hemangioma-Like Kaposi Sarcoma: Histomorphologic Features and Differential Diagnosis. 2013;2013.
- Dupin N, Jary A, Boussouar S, et al. Current and future tools for diagnosis of kaposi's sarcoma. Cancers (Basel). 2021;13(23):1-19. doi:10.3390/cancers13235927.
- 19. Patel RM, Goldblum JR, Hsi ED. Immunohistochemical detection of human herpes virus-8 latent nuclear antigen-1 is useful in the diagnosis of Kaposi sarcoma. Mod Pathol. 2004;17(4):456-460. doi:10.1038/modpathol.3800061.
- 20. Bun K, Hye L, Lee S, et al. Immunohistochemical Characteristics of Kaposi Sarcoma and its Mimicries. Korean J Pathol. 2006;1(40):361-367.
- 21. Pak F, Mwakigonja AR, Kokhaei P, et al. Kaposi's sarcoma herpesvirus load in biopsies of cutaneous and oral Kaposi's sarcoma lesions. Eur J Cancer. 2007;43(12):1877-1882. doi:10.1016/j.ejca.2007.05.023.
- 22. Almeida OP De. Clinical histological and immunohistochemical findings in oral Kaposi 's sarcoma in a series of Mexican AIDS patients . Comparative study. J Oral Pathol Med. 2009;38:328-333. doi:10.1111/j.1600-0714.2008.00740.x.
- 23. Schneider JW, Dittmer DP. Diagnosis and Treatment of Kaposi Sarcoma. Am J Clin Dermatol. 2017;18(4):529-539. doi:10.1007/s40257-017-0270-4.
- 24. Shoja Z, Safaie-naraghi Z, Jalilvand S. Molecular and Immunohistochemical Analysis of Kaposi 's Sarcoma Patients. doi:10.22034/jbr.2019.84225.
- 25. Hammock L, Reisenauer A, Wang W, Cohen C, Birdsong G, Folpe AL. Latency-associated nuclear antigen expression and human herpesvirus-8 polymerase chain reaction in the

- evaluation of Kaposi sarcoma and other vascular tumors in HIV-positive patients. Mod Pathol. 2005;18:463-468. doi:10.1038/modpathol.3800221.
- Akinde O, Obadofin O, Adeyemo T, et al. Kaposi Sarcoma among HIV Infected Patients in Lagos University Teaching Hospital, Nigeria: A 14Year Retrospective Clinicopathological Study. J Skin Cancer. 2016;2016:1-6. doi:10.1155/2016/9368023.
- 27. Tindwa CH, Maunda KK. Survival and its determinants of Kaposi sarcoma in Tanzania: Retrospective study. J Clin Oncol. 2014;32(15\_suppl):e20607-e20607. doi:10.1200/jco.2014.32.15\_suppl.e20607.
- 28. Kamyab K, Ehsani AH, Azizpour A, et al. Demographic and histopathologic study of Kaposi's sarcoma in a dermatology clinic in the years of 2006 to 2011. Acta Med Iran. 2014;52(5):381-384.
- 29. Soon GST, Petersson F, Thong MKT, Tan CL. Primary Nasopharyngeal Kaposi Sarcoma as Index Diagnosis of AIDS in a Previously Healthy Man. Head Neck Pathol. 2019;13(4):664-667.doi:10.1007/s12105-018-0954-y.

#### Peer Reviewed

**Competing Interests:** None declared.

**Funding:** The study did not receive any funding.

Received: 02 April 2024; Accepted: 06 December 2024

**Cite this article as** Elias ME & Mwakigonja RA. Evaluation of Clinical and Histopathological Diagnosis of Kaposi's sarcoma at Muhimbili National Hospital, Dar es Salaam, Tanzania. *East Afr Health Res J.* 2024;8(3):394-401. <a href="https://doi.org/10.24248/eahrj.v8i3.809">https://doi.org/10.24248/eahrj.v8i3.809</a>

© Elias et al. This is an open-access article distributed under the terms of the Creative Commons Attribution License, which permits unrestricted use, distribution, and reproduction in any medium, provided the original author and source are properly cited. To view a copy of the license, visit <a href="http://creativecommons.org/licenses/by/4.0/">http://creativecommons.org/licenses/by/4.0/</a>. When linking to this article, please use the following permanent link: <a href="https://doi.org/10.24248/eahrj.v8i3.809">https://doi.org/10.24248/eahrj.v8i3.809</a>